NST II Psychology NST II Neuroscience (Module 5)

# Brain Mechanisms of Memory and Cognition – 2

# Motion processing; spatial cognition; parietal cortex

**Rudolf Cardinal** 

Department of Experimental Psychology

Monday 13, 20, 27 Jan; 3, 10, 24 Feb 2003; 10 am Physiology Main Lecture Theatre



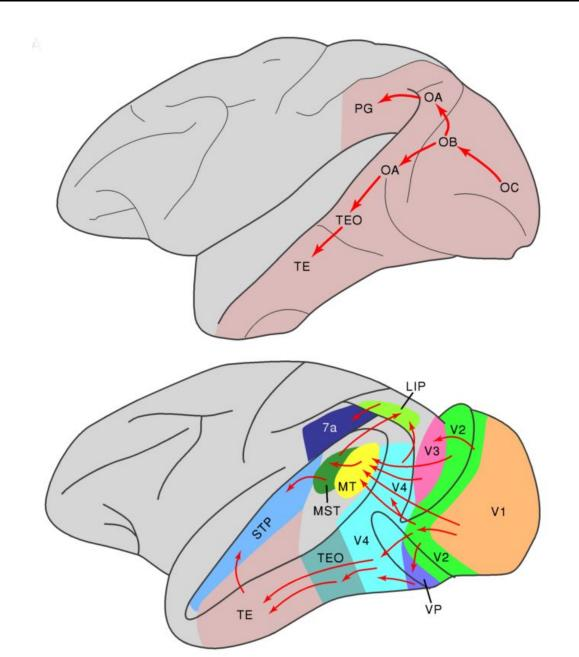

#### Concurrent (parallel) processing begins at the retina

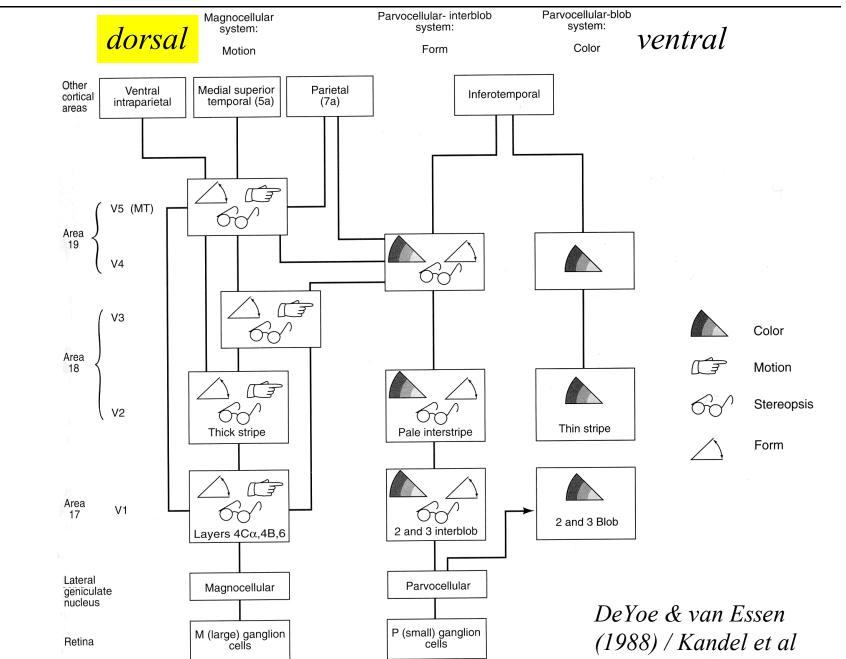

#### Information flow in the visual streams

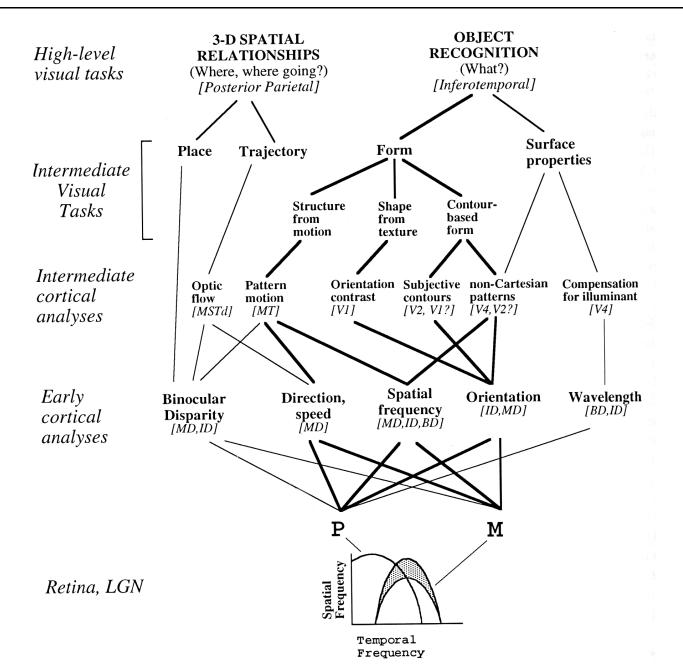

### Colour (V4) and motion (V5)

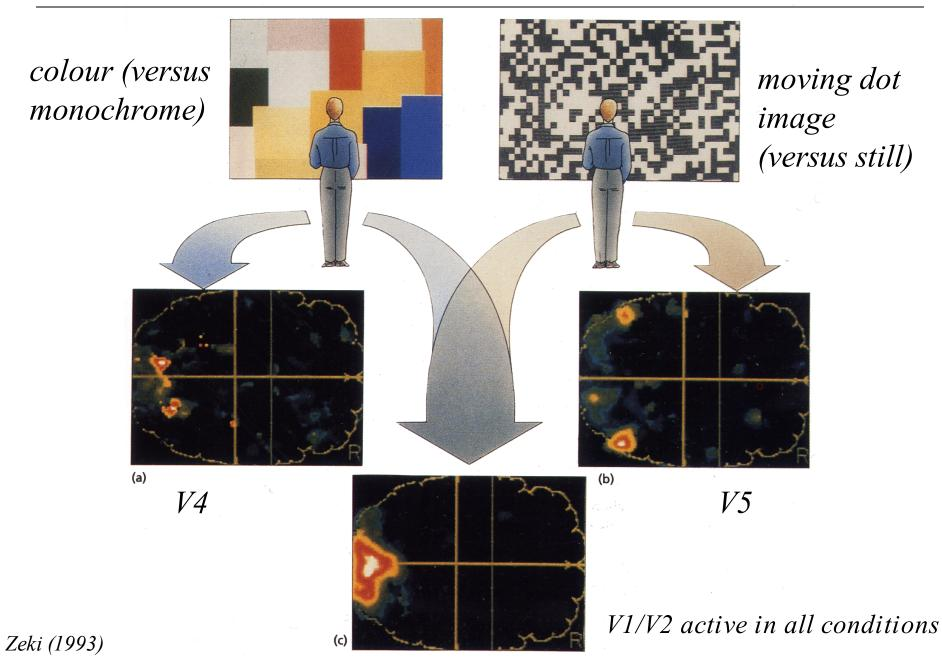

Blindsight: residual visual function after V1 lesions

#### Blindsight: detection of visual stimuli without perception

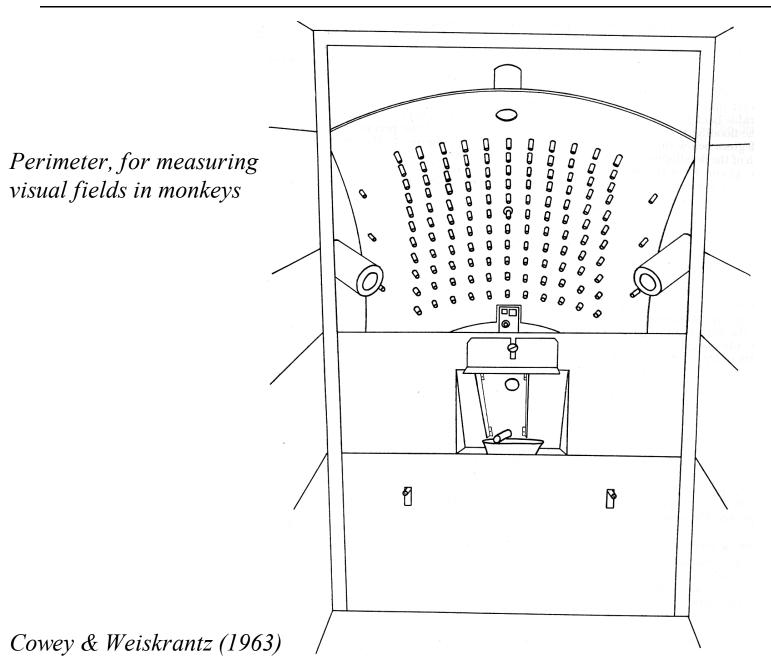

### Blindsight: Helen



Fig. 15 The bilaterally destriated monkey Helen roamed freely among the objects in the test arena. She would, however, bump into the obstacle made of transparent perspex, as shown, revealing that her navigation was not based on non-visual cues. (Photographs taken from a film by N. Humphrey, and published with his kind permission.)

Blindsight: patient D.B. in a forced-choice discrimination

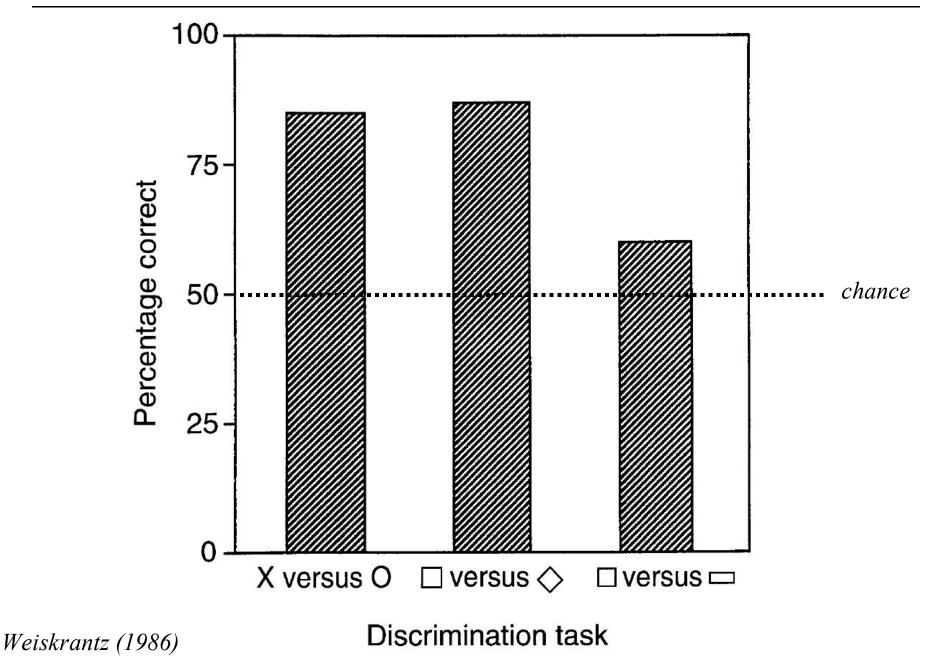

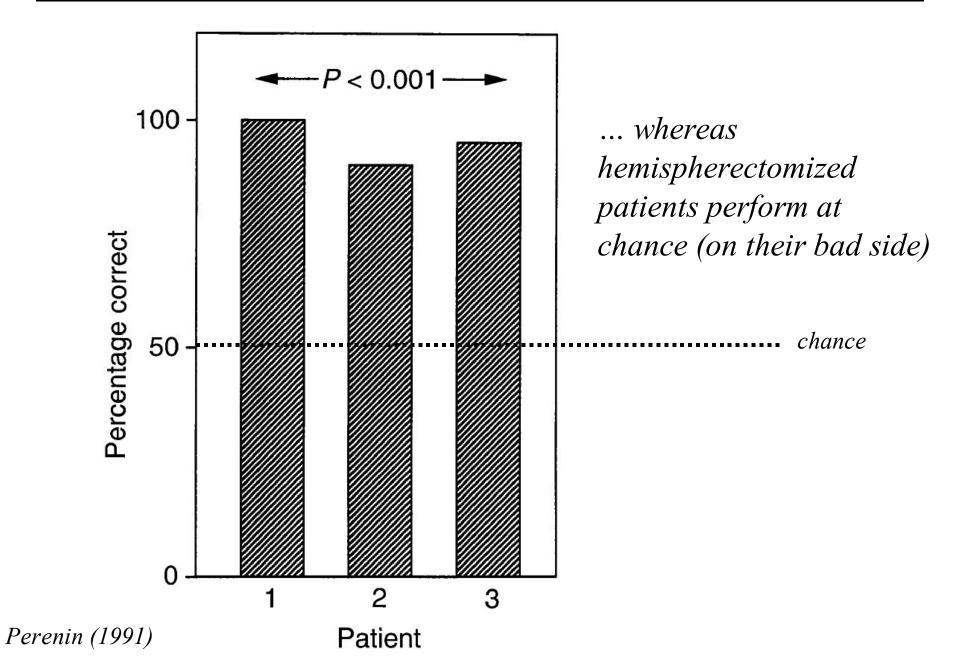

*Effects of parietal cortex lesions. Bálint's syndrome; neglect* 

#### Optic ataxia: impaired visual guidance of movement

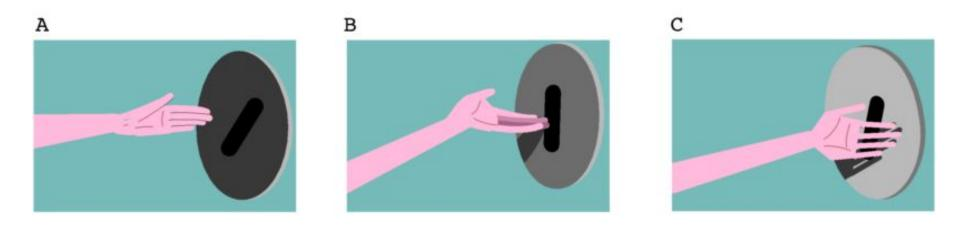

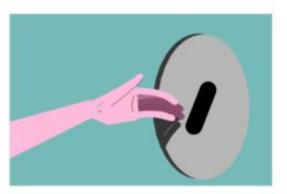

Ipsilesional field Accurate reaching

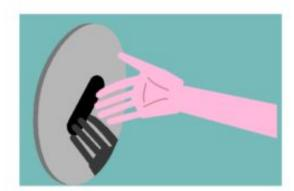

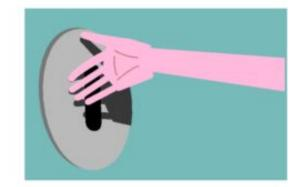

Contralesional field Orientation errors Directi

Directional errors

## 'Are there circles of two different colours?'

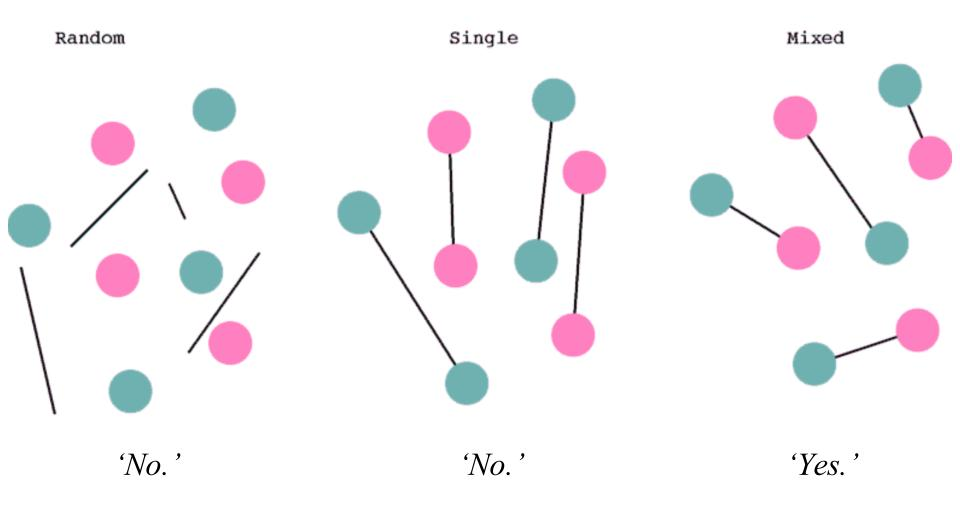

Humphreys & Riddoch (1993)

#### Neglect: drawings from memory

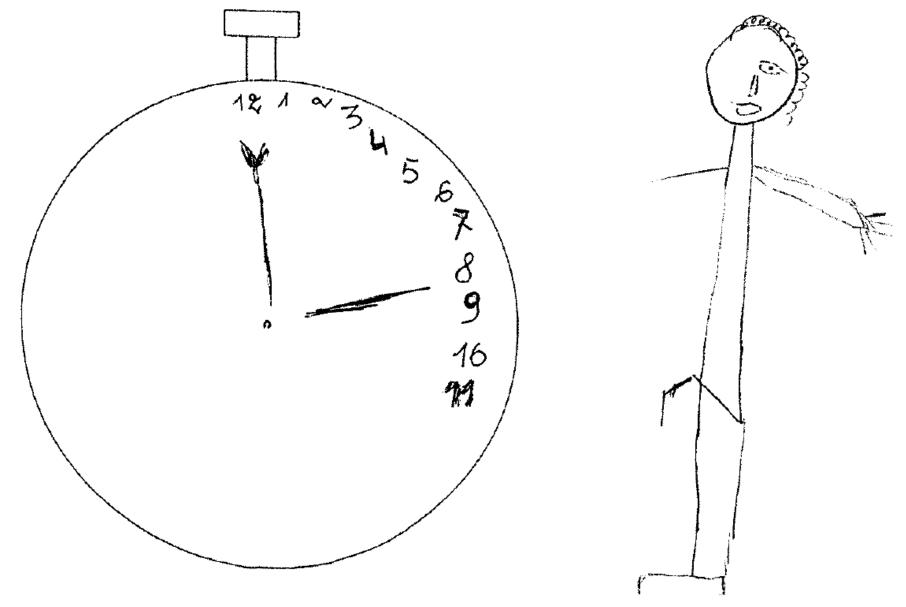

Beschin et al. (2000)

#### Sensory extinction following partial recovery from neglect



#### Neglect is attentional: the Piazza del Duomo, Milan (1)



Bisiach & Luzzatti (1978)

#### Neglect is attentional: the Piazza del Duomo, Milan (2)





Bisiach & Luzzatti (1978)

#### Object-centred neglect

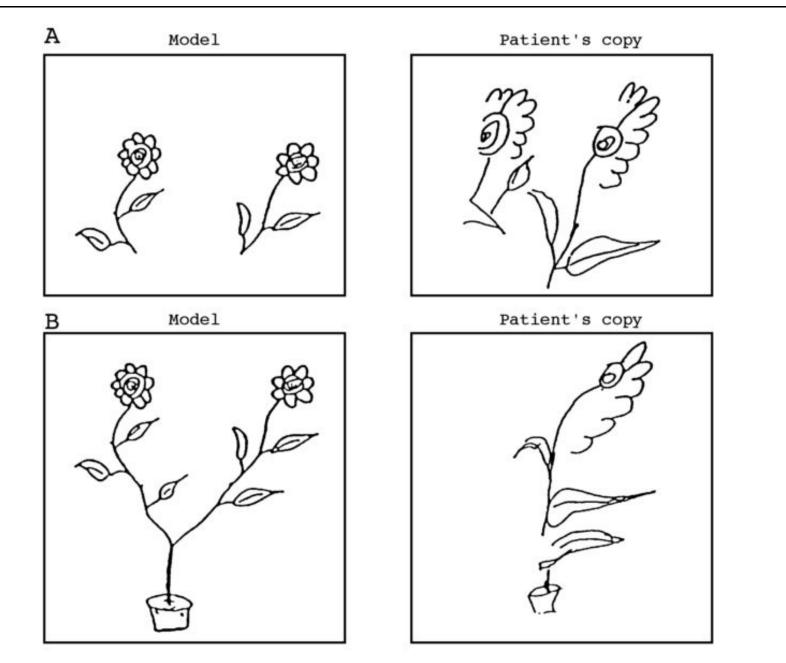

#### Cortical regions damaged in neglect

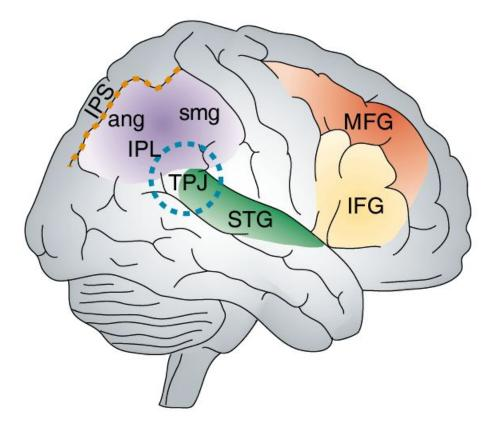

- TPJ = temporo-parietal junction
- IPL = inferior parietal lobule (ang = angular gyrus; smg = supramarginal gyrus)
- IPS = intraparietal sulcus
- STG = superior temporal gyrus
- MFG = middle frontal gyrus
- IFG = inferior frontal gyrus

Husain & Rorden (2003) Nature Rev Neuro 4: 26

#### Left/right asymmetry of function in the TPJ

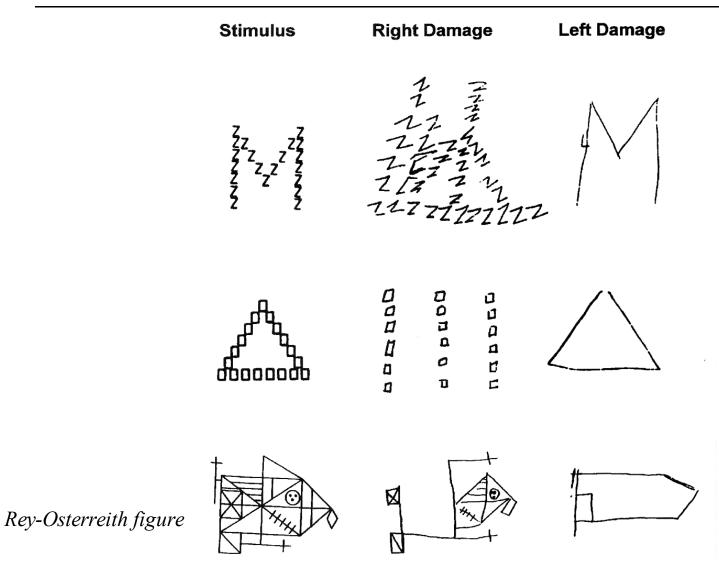

FIGURE 44.9 Examples of drawings of a stimulus by patients with left or right hemisphere damage. (Adapted from Robertson and Lamb, 1991.)

Parietal cortex: anatomy and electrophysiology

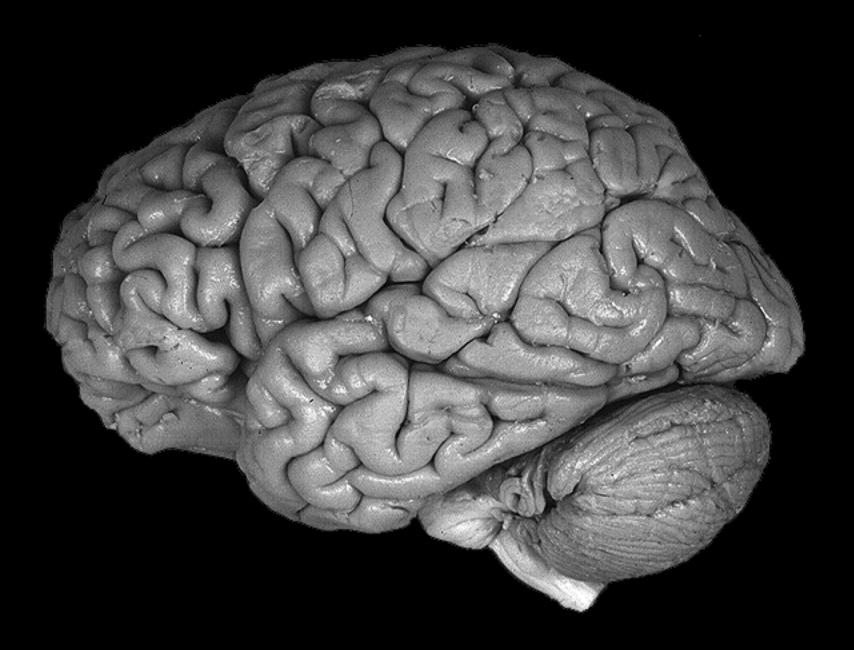

#### Parietal cortex (with the intraparietal sulcus 'unfolded')

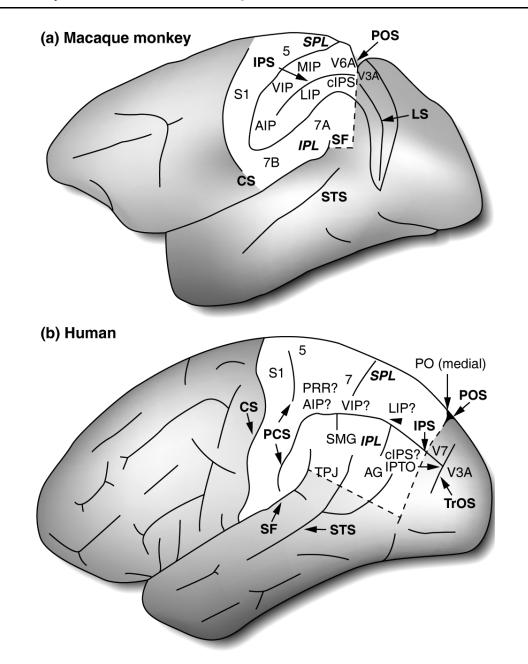

#### LIP neuronal responses

A Stimulus in receptive field no saccade

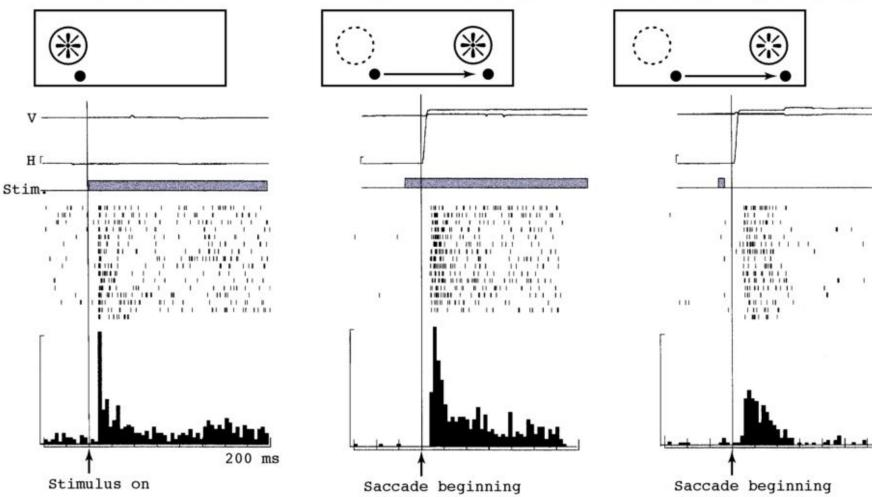

Saccade brings receptive

field onto stimulus

С

Saccade brings receptive field

onto location of previous stimulus

Duhamel et al. (1992) Science 255: 90

#### VIP neuronal responses: polymodal, 'head-centred'

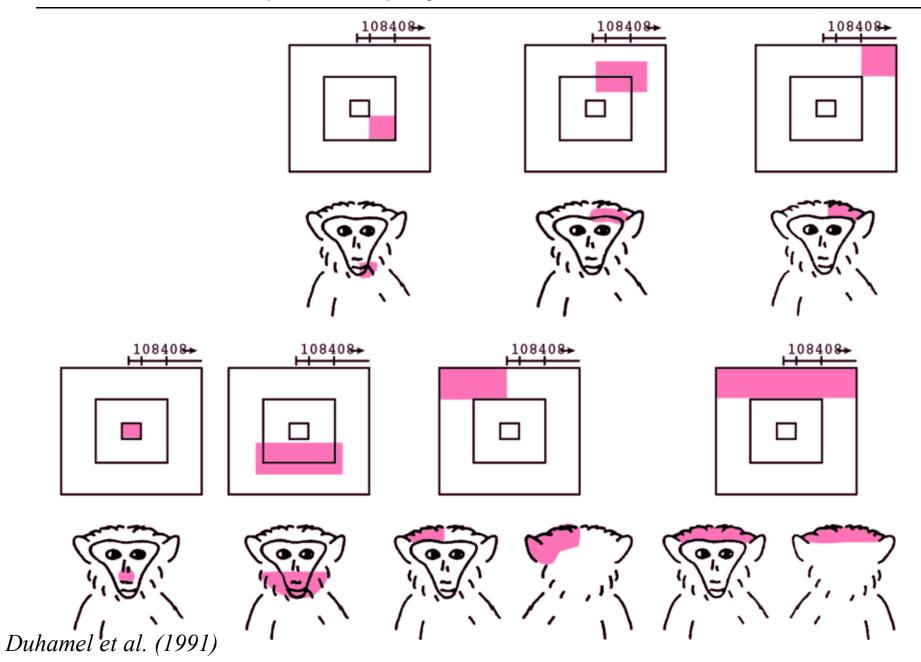

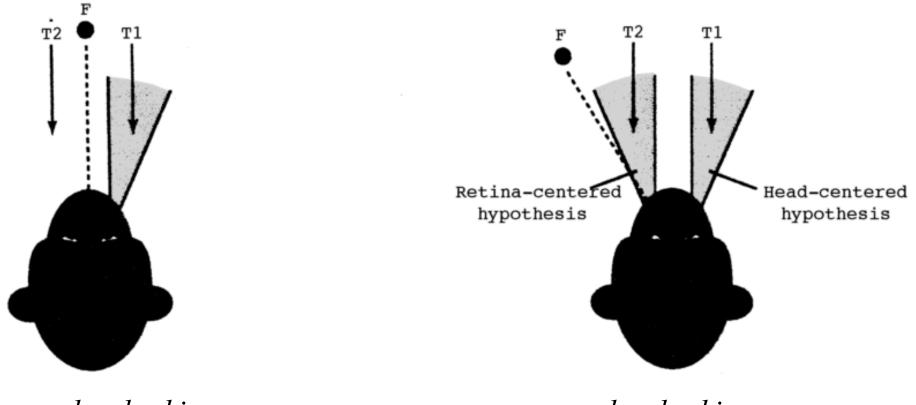

monkey looking straight ahead (at F); grey = receptive field monkey looking 30° to left (at F)

#### Electrophysiology - 7a, 7b, AIP: visuomotor control

• 7a: Similar to LIP. Visual receptive fields; also respond to position of eyes in orbits; thus may e.g. respond best to stimulus in RF when eye in a certain position.

• 7a: Activity related to saccades, visual pursuit, and also movement of arm towards a target (N.B. relevance to optic ataxia) and manipulation of an object. *Visuomotor*.

• 7b: Response to somatosensory as well as visual input.

• AIP: involved in visual guidance of precise hand movements. *Visuomotor*. Receives info about 3D properties of objects from other parietal regions. Active during all phases of grasping activity.

#### Electrophysiology - 5: somatomotor control ('active touch')?

• 5: Predominantly somatosensory and proprioceptive input (N.B. is adjacent to primary somatosensory cortex). Responds e.g. to active touching, but not to passive visual or cutaneous stimulation.

The dorsal stream: visuomotor control

#### Perception of object size versus grasping

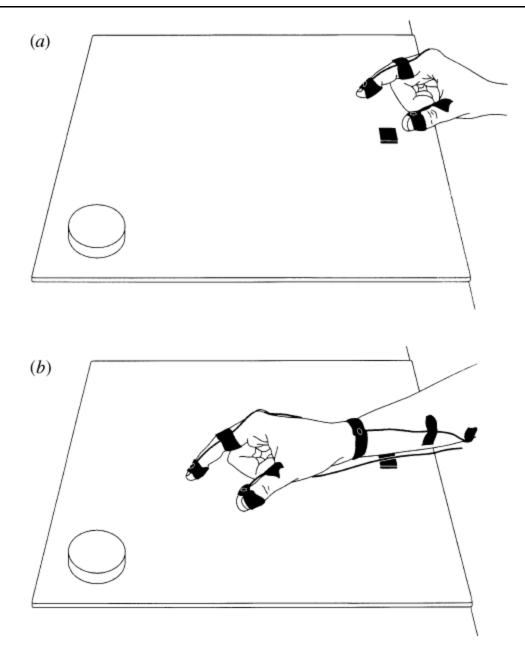

#### Milner (1998)

#### Impaired perception of object size, but normal actions

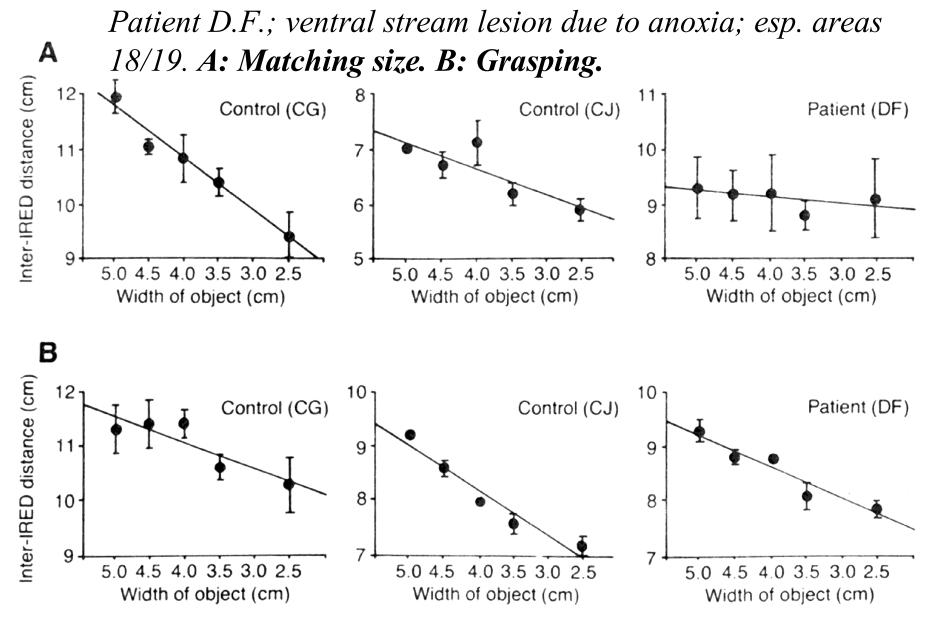

Goodale et al. (1991) Nature 349: 154

#### Impaired perception of orientation, but normal actions

Patient D.F.; ventral stream lesion (due to anoxia secondary to carbon monoxide poisoning); esp. areas 18/19

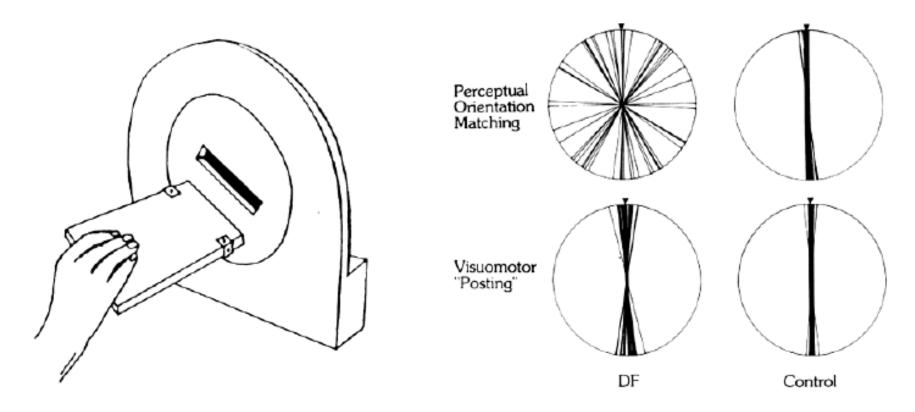

Milner et al. (1991) Brain 114: 405

#### Object constancy in the ventral stream (1 - shadow)



Weiskrantz & Saunders (1984) - impaired by TE (inferotemporal) lesions, not parietal lesions

#### Object constancy in the ventral stream (2 - size, orientation)



FIG. 3. Photographs of all stimulus objects with size and orientation transforms. View of object in the centre of each panel is of the standard training object. The forward views are of the two size transforms, and the back views are of the two orientation transforms. The label for each panel indicates the order in which the problem was presented to each group (*see* Appendix).

#### Weiskrantz & Saunders (1984) - impaired by TE (inferotemporal) lesions, not parietal lesions

• Ventral stream is *object-centred*. Object detection largely irrespective of position, sometimes independent of viewpoint, etc. Required for visual awareness?

• **Dorsal stream is** *visuomotor*. High spatial precision for guidance of action. Unconscious?

• The posterior parietal cortex maintains multiple maps of space with which it can control actions; some approximate allocentric maps (independent of eye/body position to a degree).

• The posterior parietal cortex has *attentional* functions, separate from its visuomotor functions. To be continued...

